Mr T.

Mr. T.

- SPA 4 ans
- Découverte sur tdm abdo / sd cannabinoïde !
- 2 ans sous anti TNF : OK

Mr. T.

- Echappement 2020

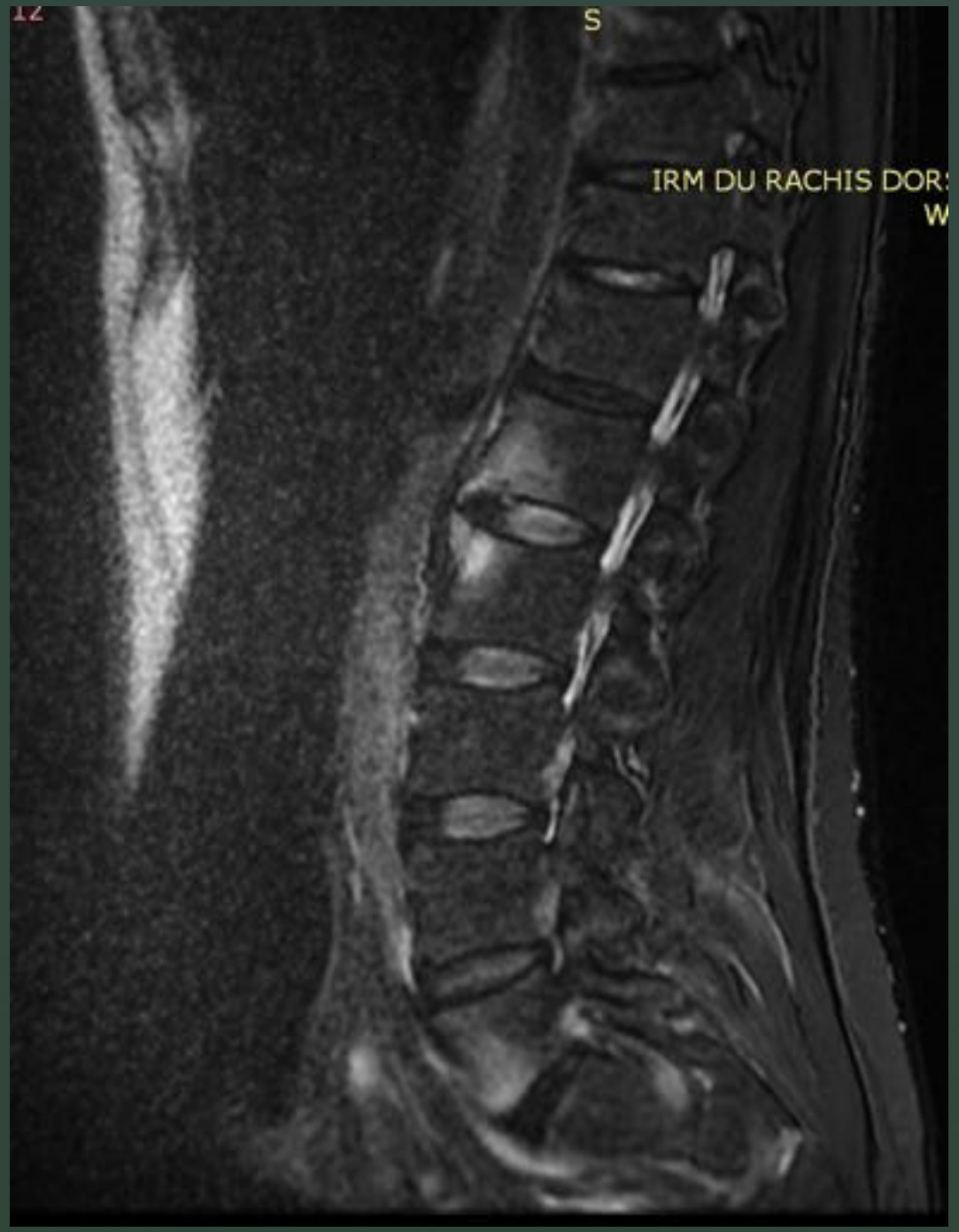

S
IRM DU RACHIS DORSO-LOMBAIRE SANS IV
Im: 7/12
Se: 3
S
IRM DU RACHIS DORSO-LOMBAIR
WATER: Sag
A

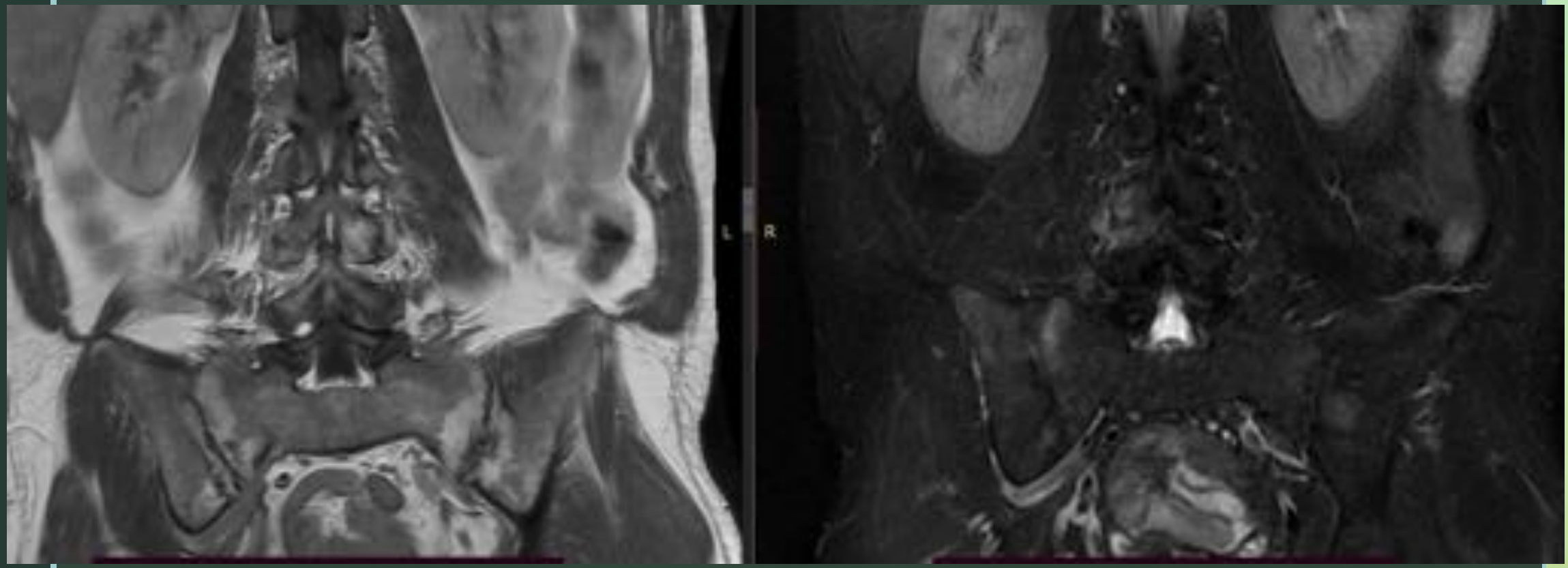
L
R

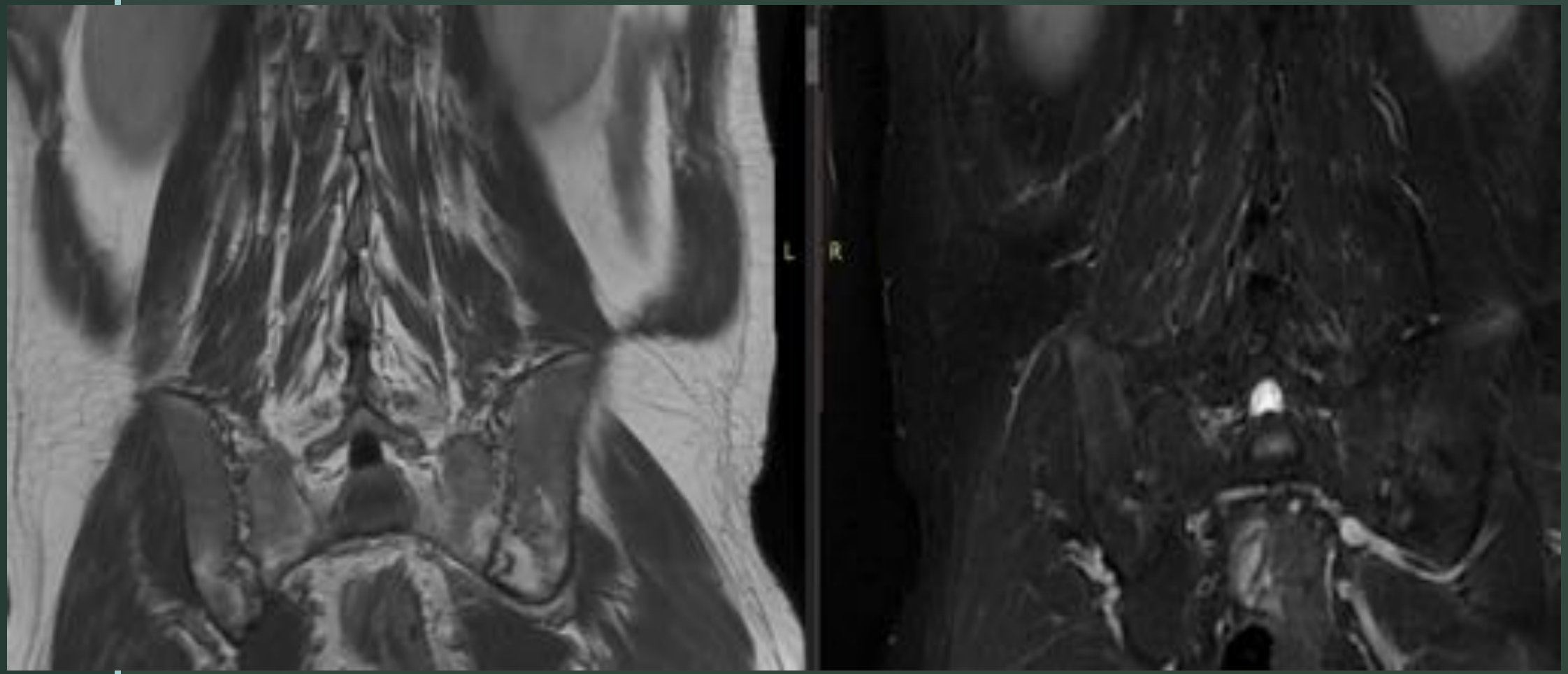
L
R

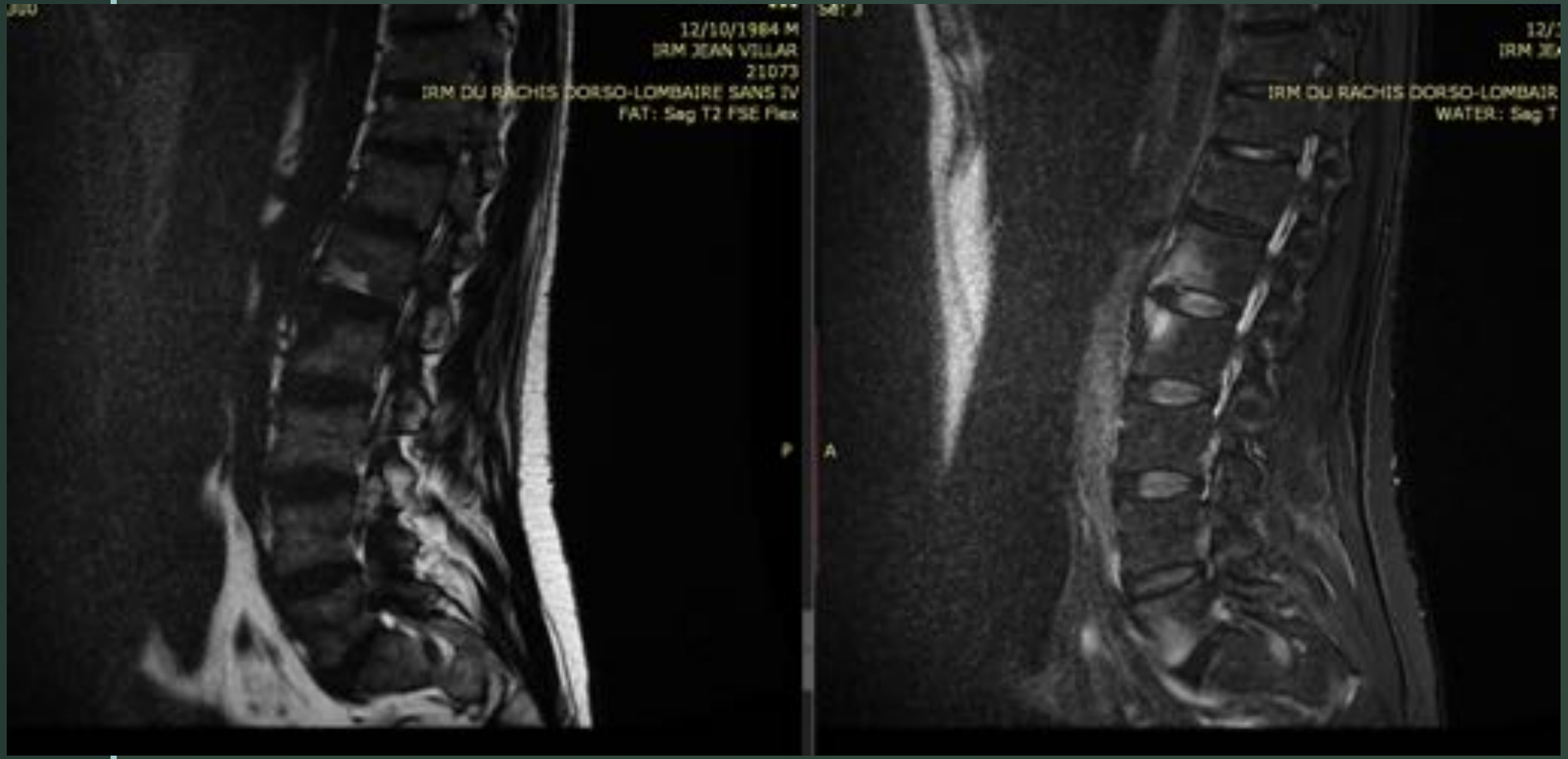
12/10/1984 M
IRM JEAN VILLAR
21073
IRM DU RACHIS DORSO-LOMBAIRE SANS IV
FAT: Sag T2 FSE Flex
P
A
IRM DU RACHIS DORSO-LOMBAIR
WATER: Sag T

Mr. T.

- Dernière image : T2 water et FAT :
- OK pour reprise anti TNF (certoluzimab pegol)