

Dossier Audrey Mme P

Mme, P 56 ans

- ATCD gastrite (07/2020)
- depuis mars 2021 : douleurs pubiennes inflammatoires, douleurs au repos RN + DM 15 min, impulsive à la toux,
- lombalgie et pigalgie droite mécanique depuis novembre 2020
- Cliniquement :
- douleurs à la palpation du pubis, pas de s inflammatoires locaux, pas d'écoulement
- Hanches libres
- Sd rachidien, douleurs en extension du RL
- manœuvre de Lasègue déclenche la douleurs de fesse

- Bio 27/03/21: VS 87 mm CRP 38 mg/l NFS N

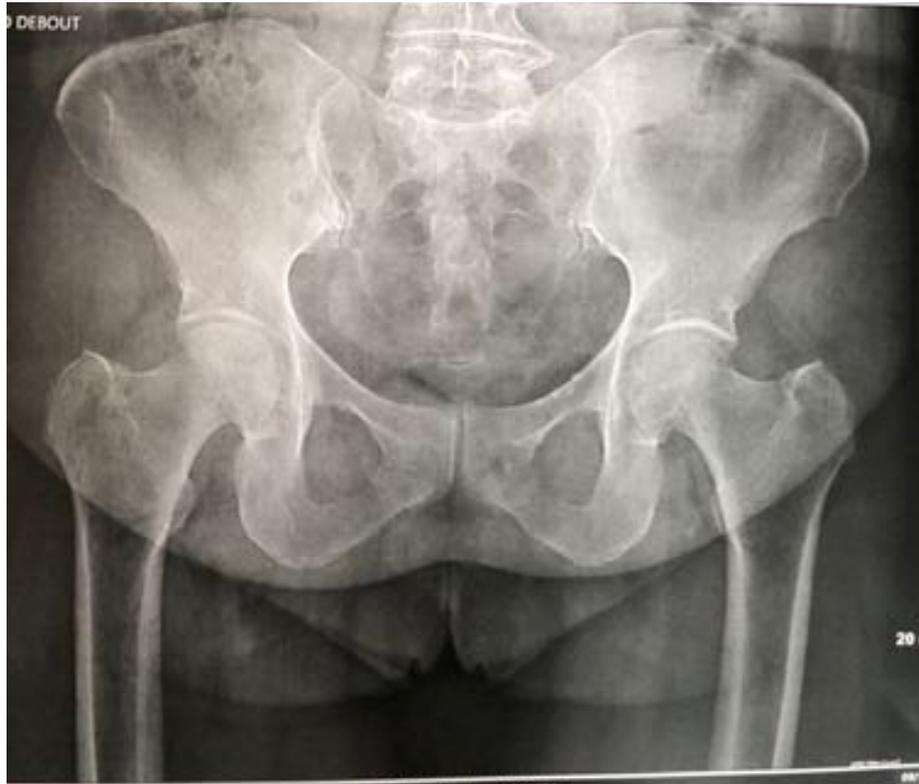

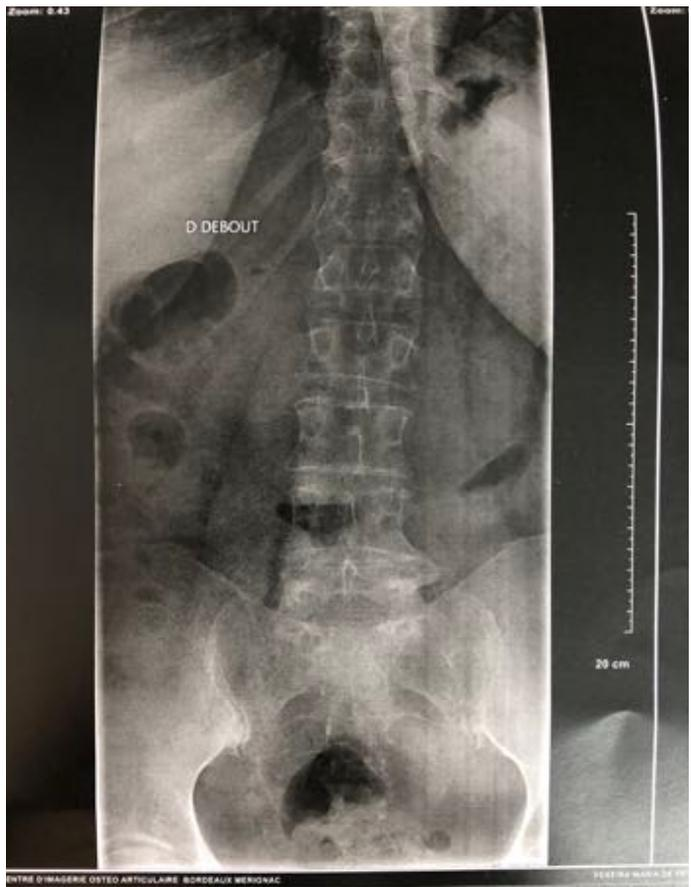

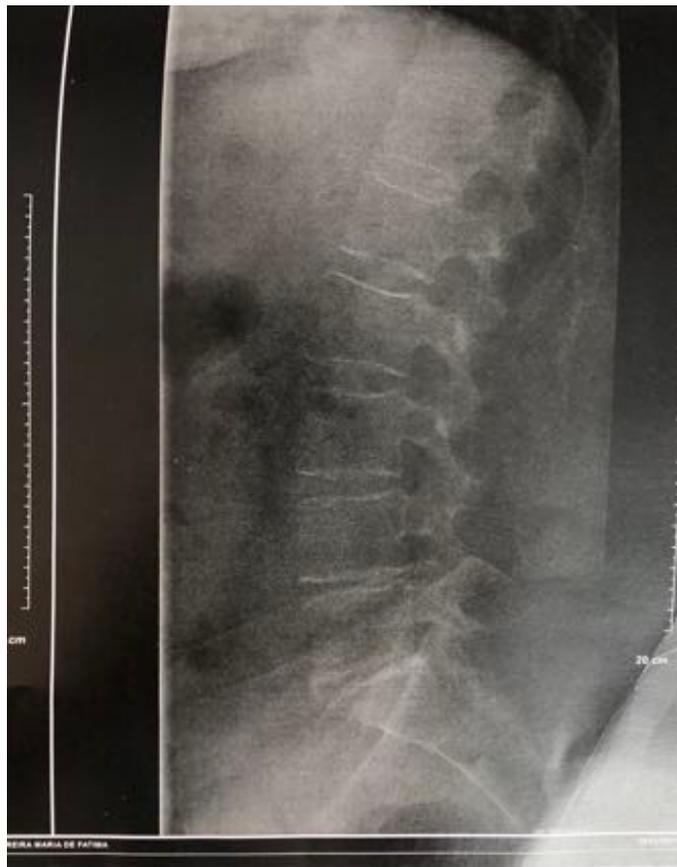

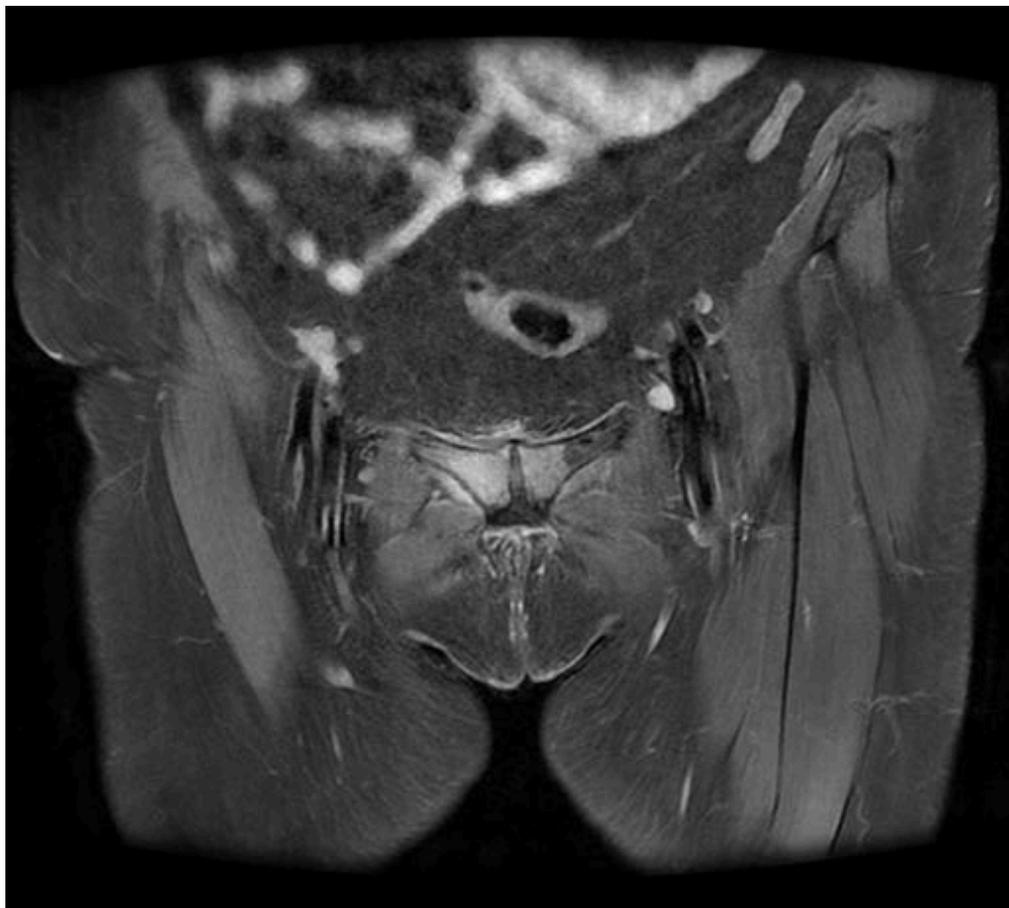

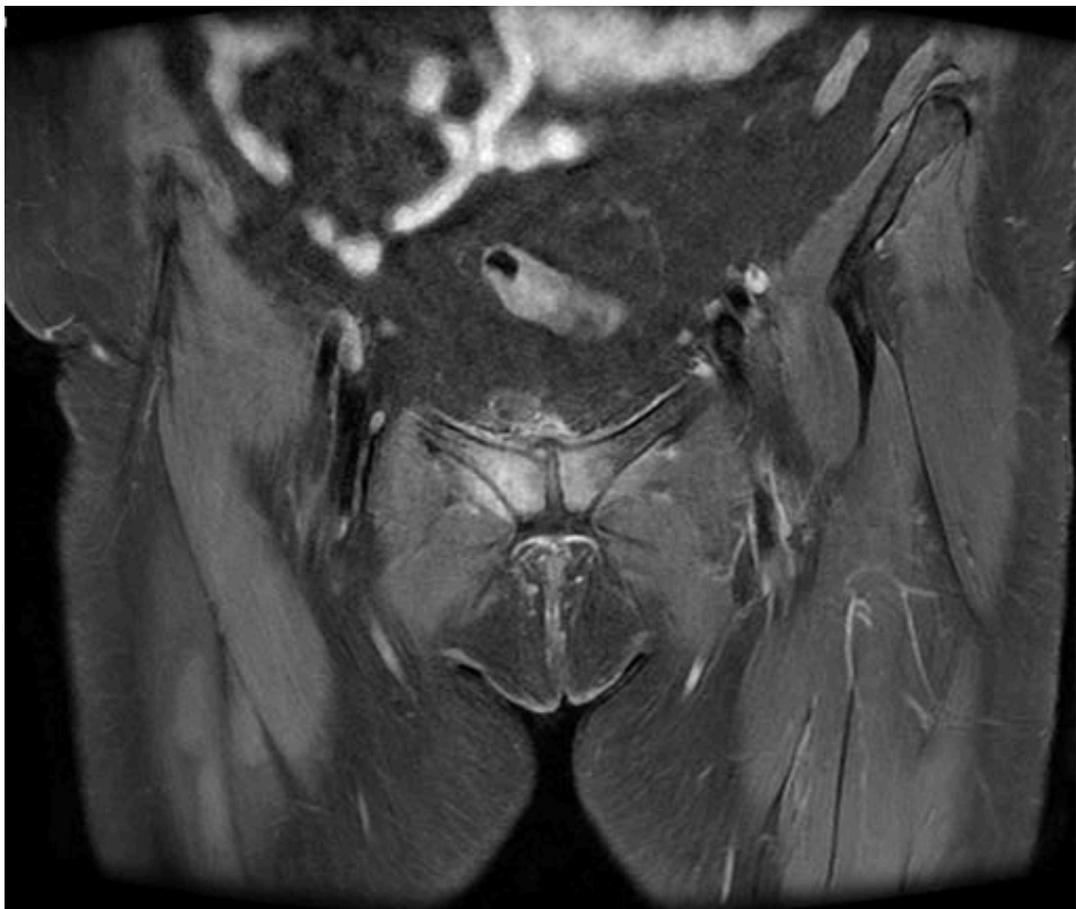

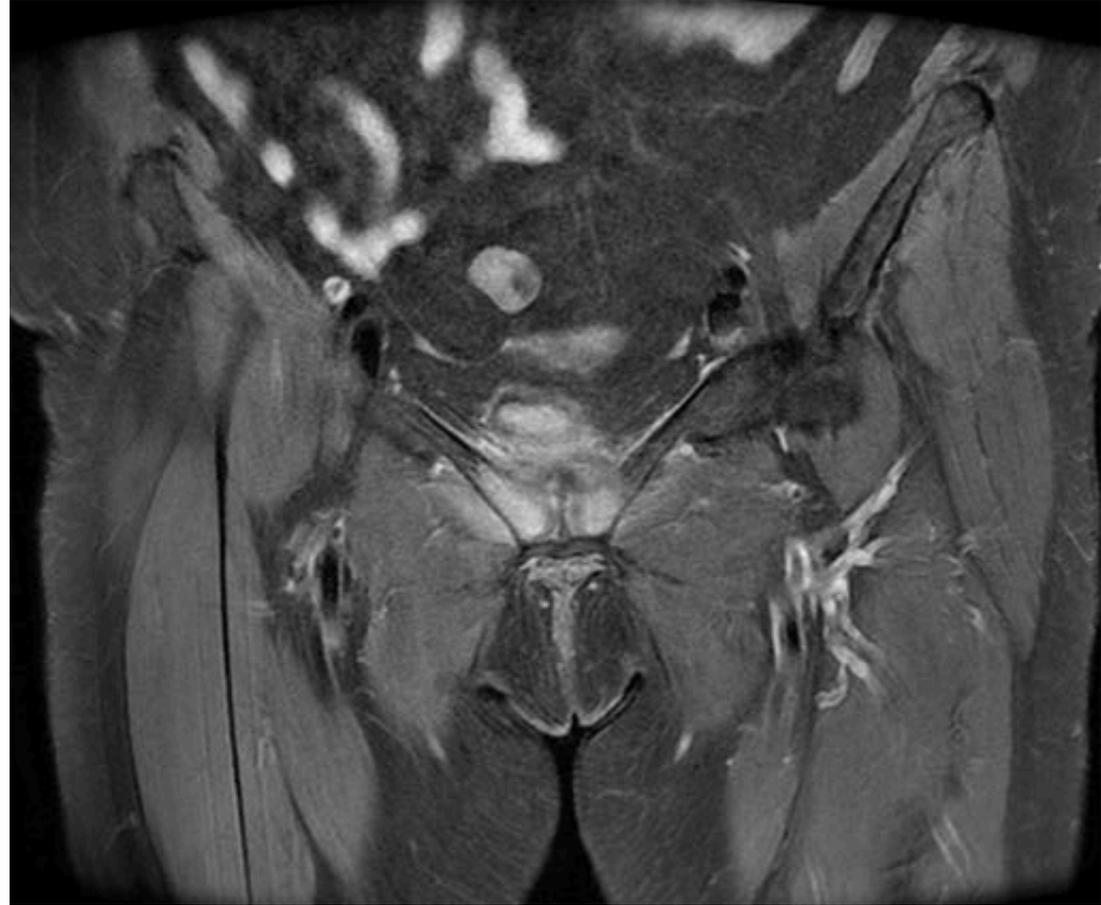

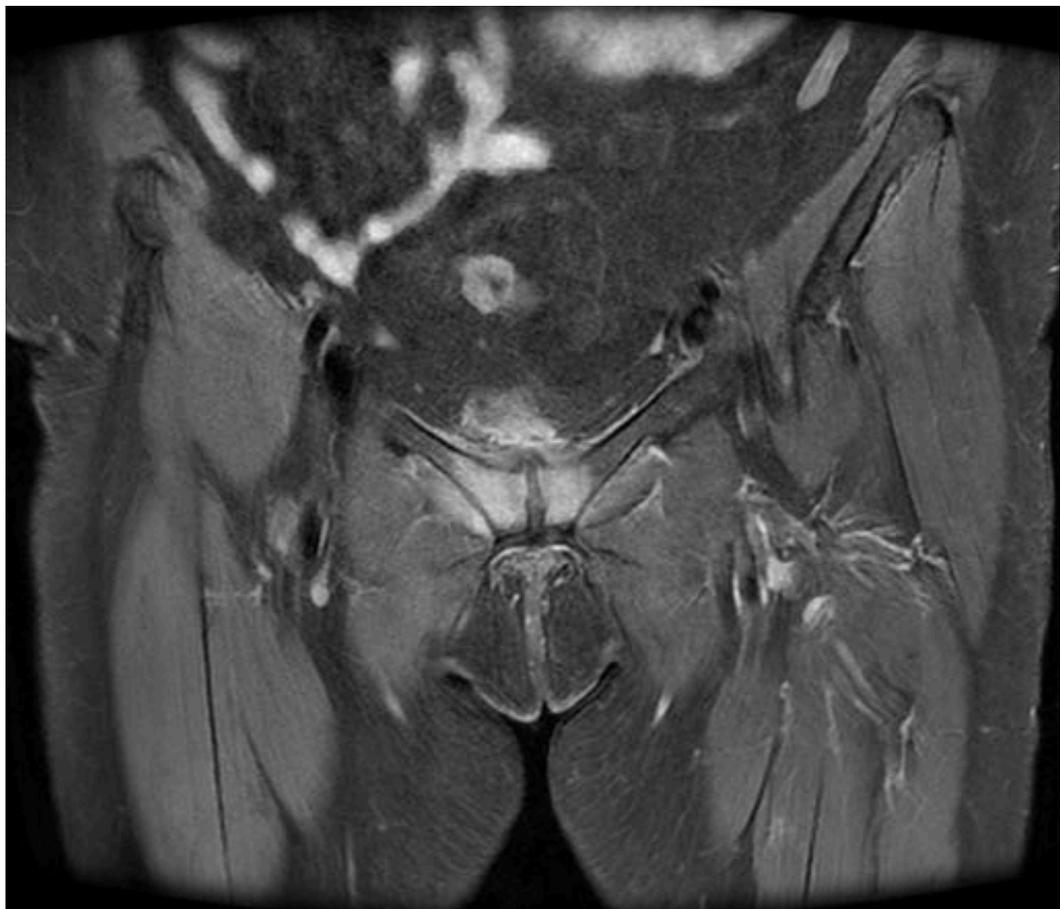

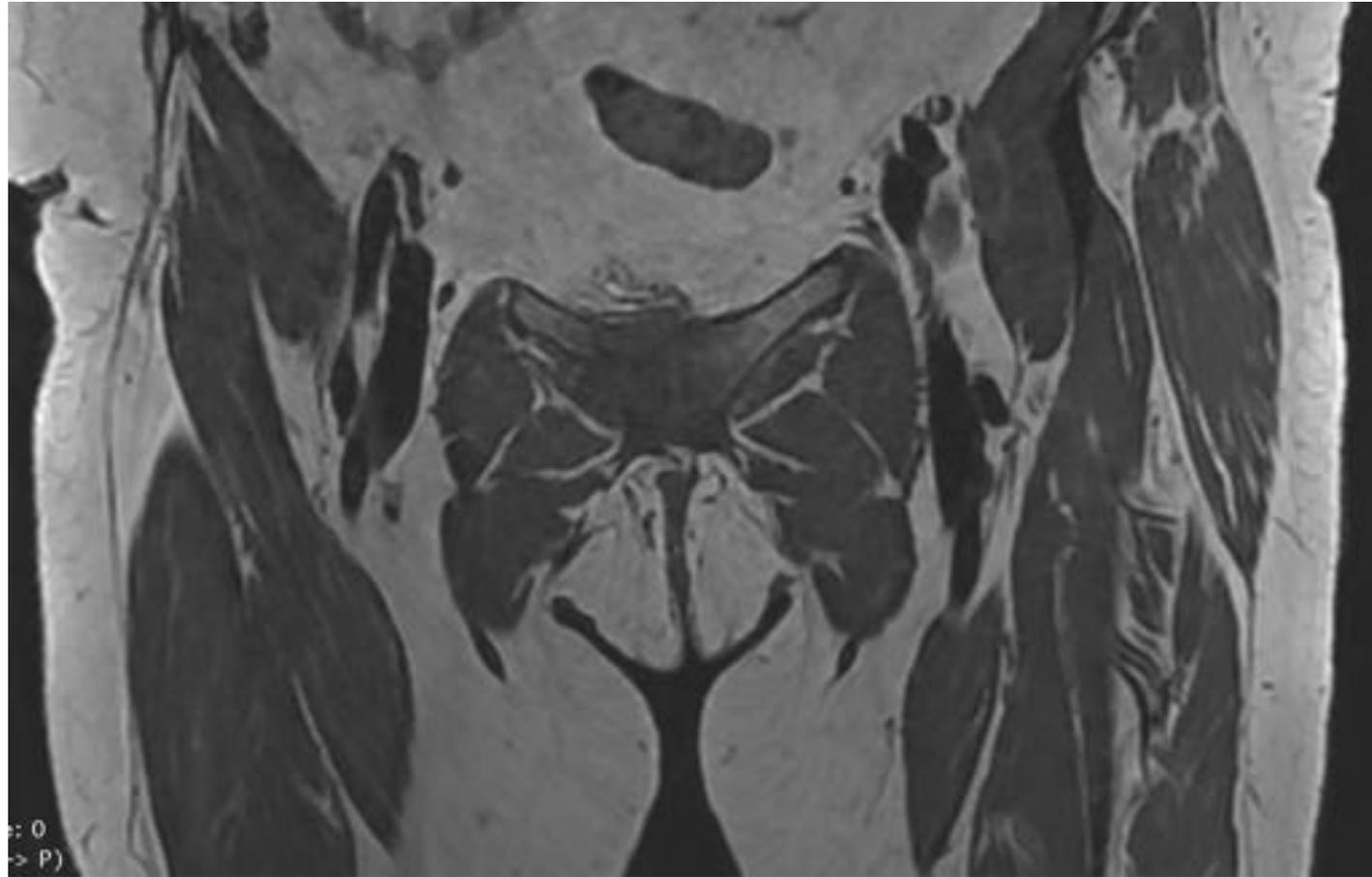

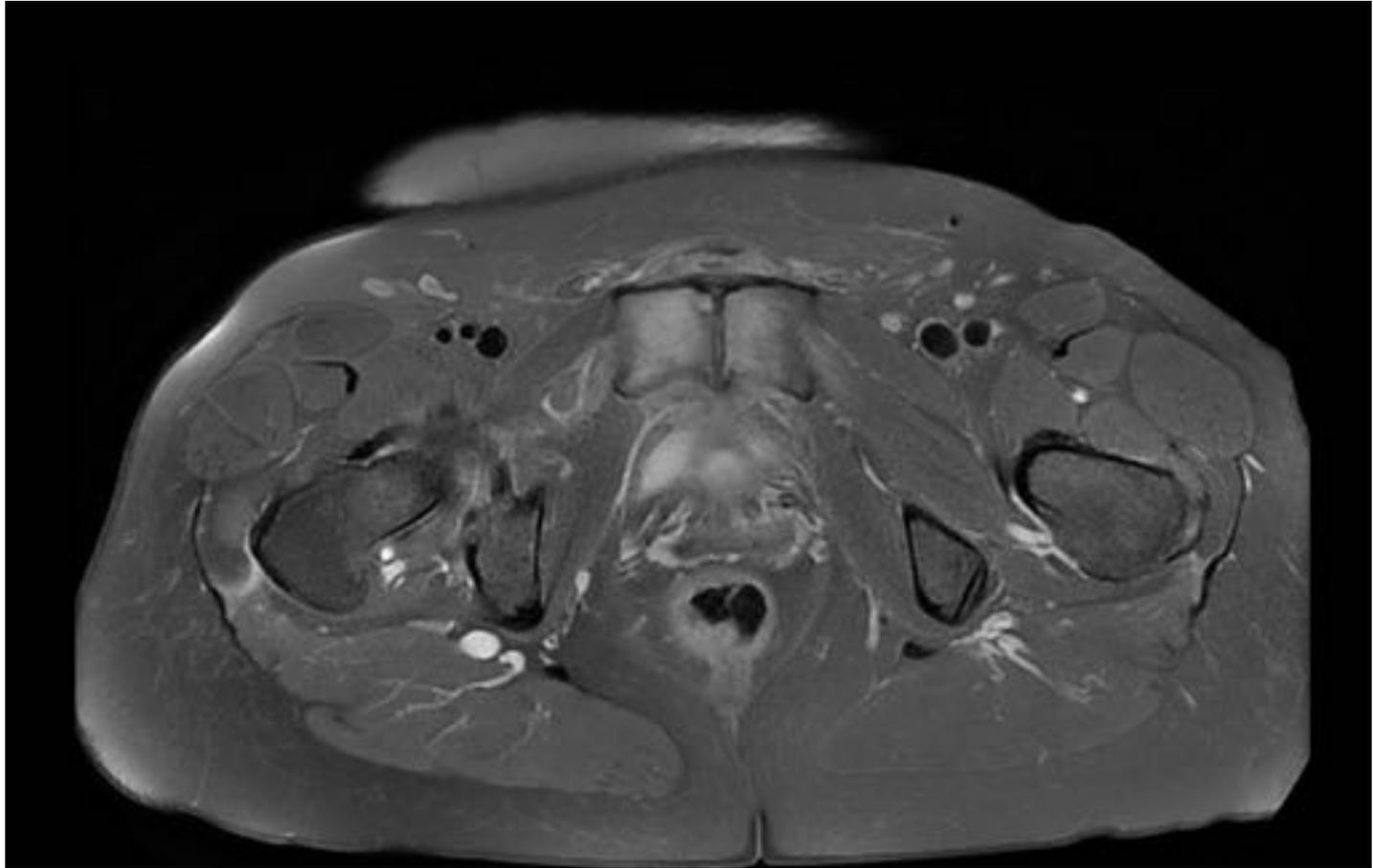

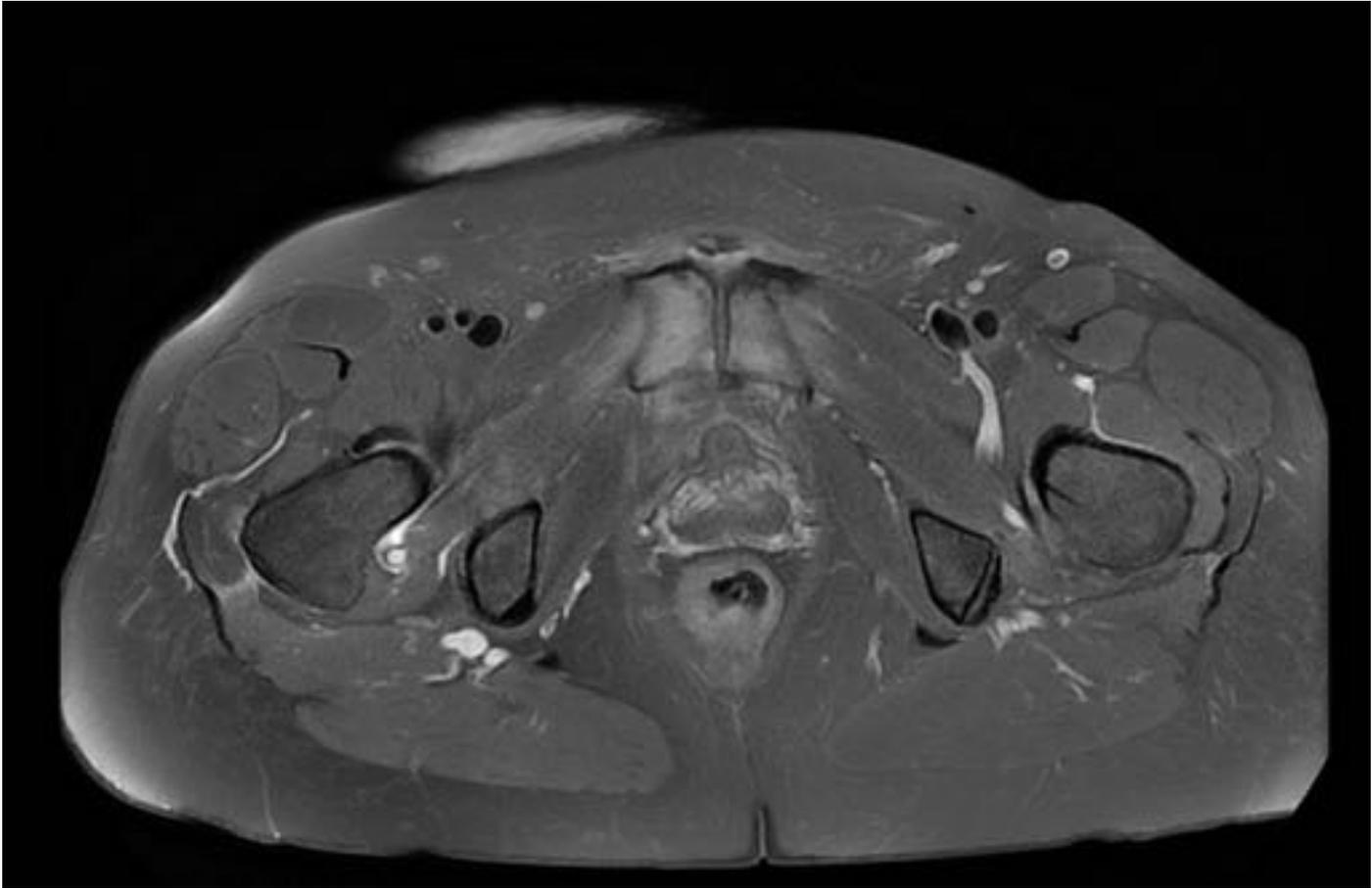

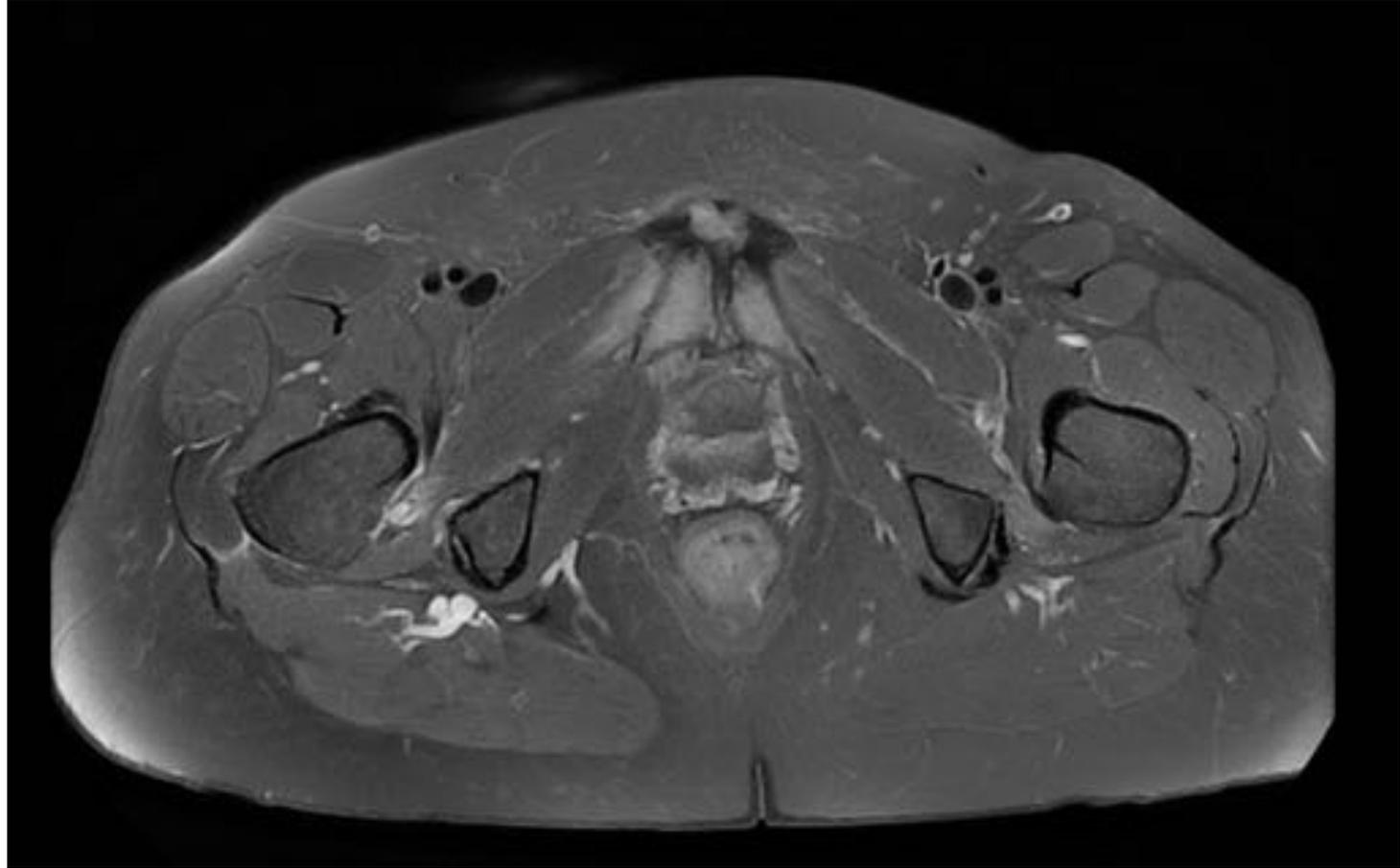

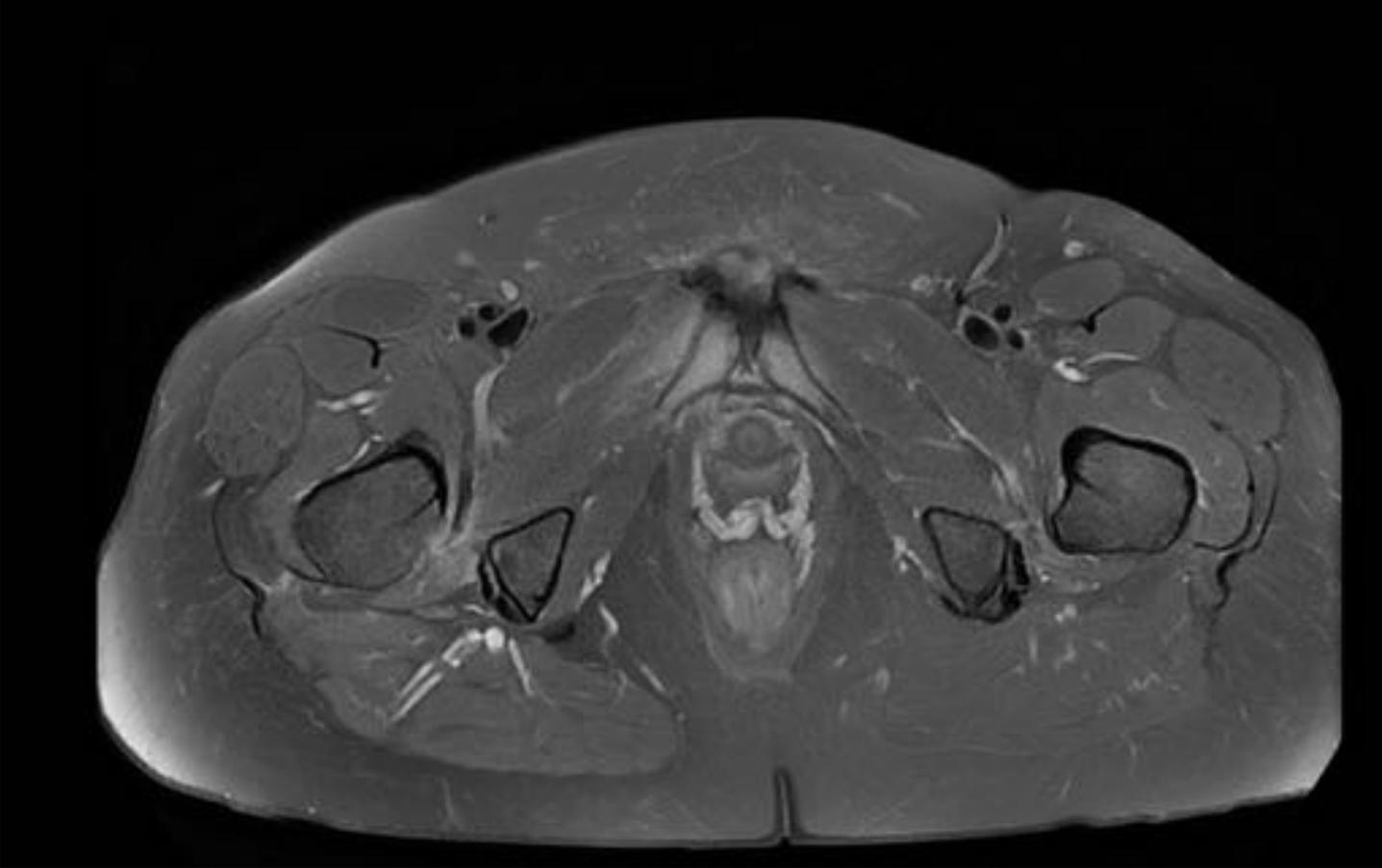

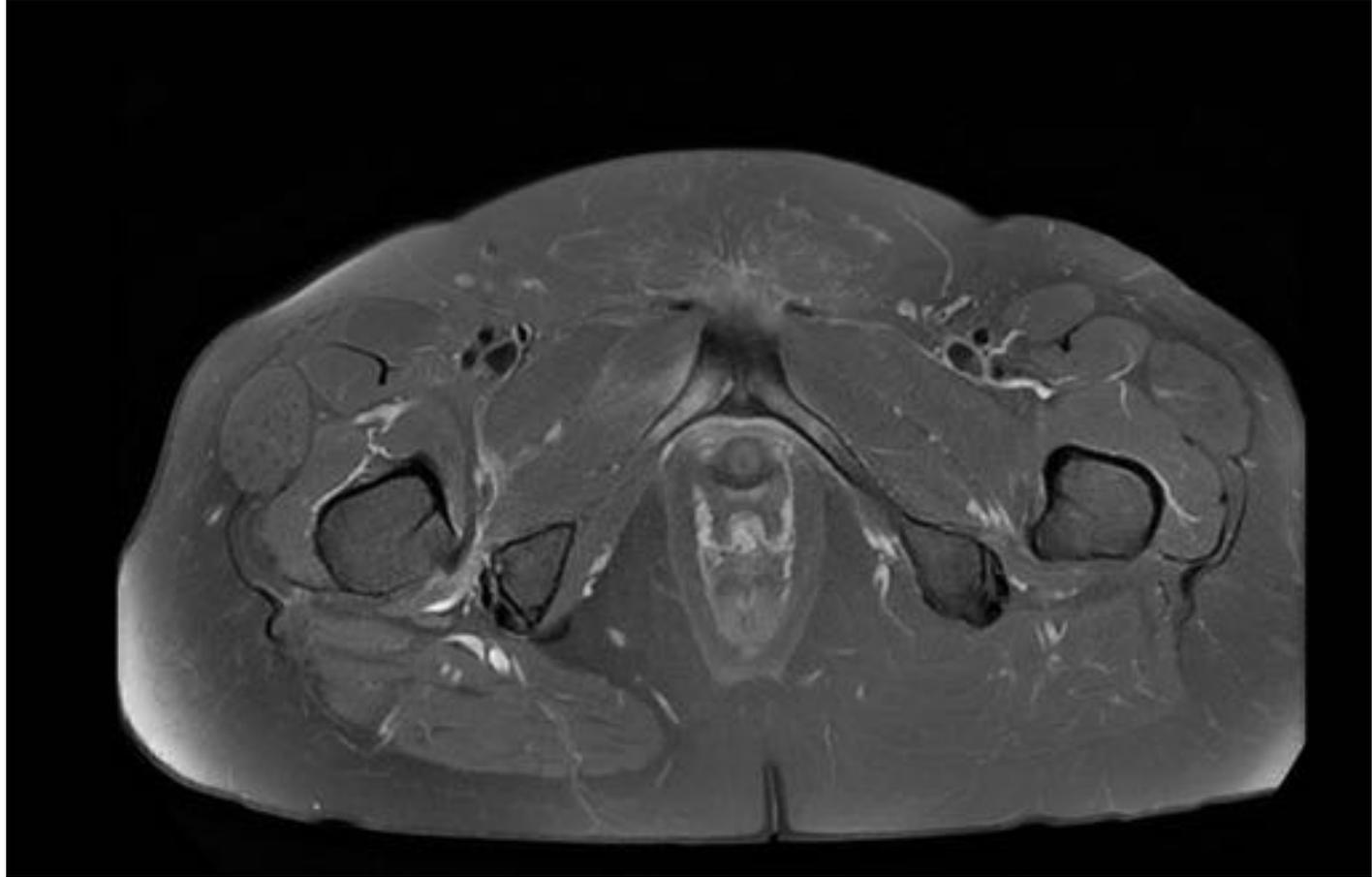

- Radio maisn poignets genoux : pas de liseré de CCA
- Bio Ca, PTH, Mg, ferritine N

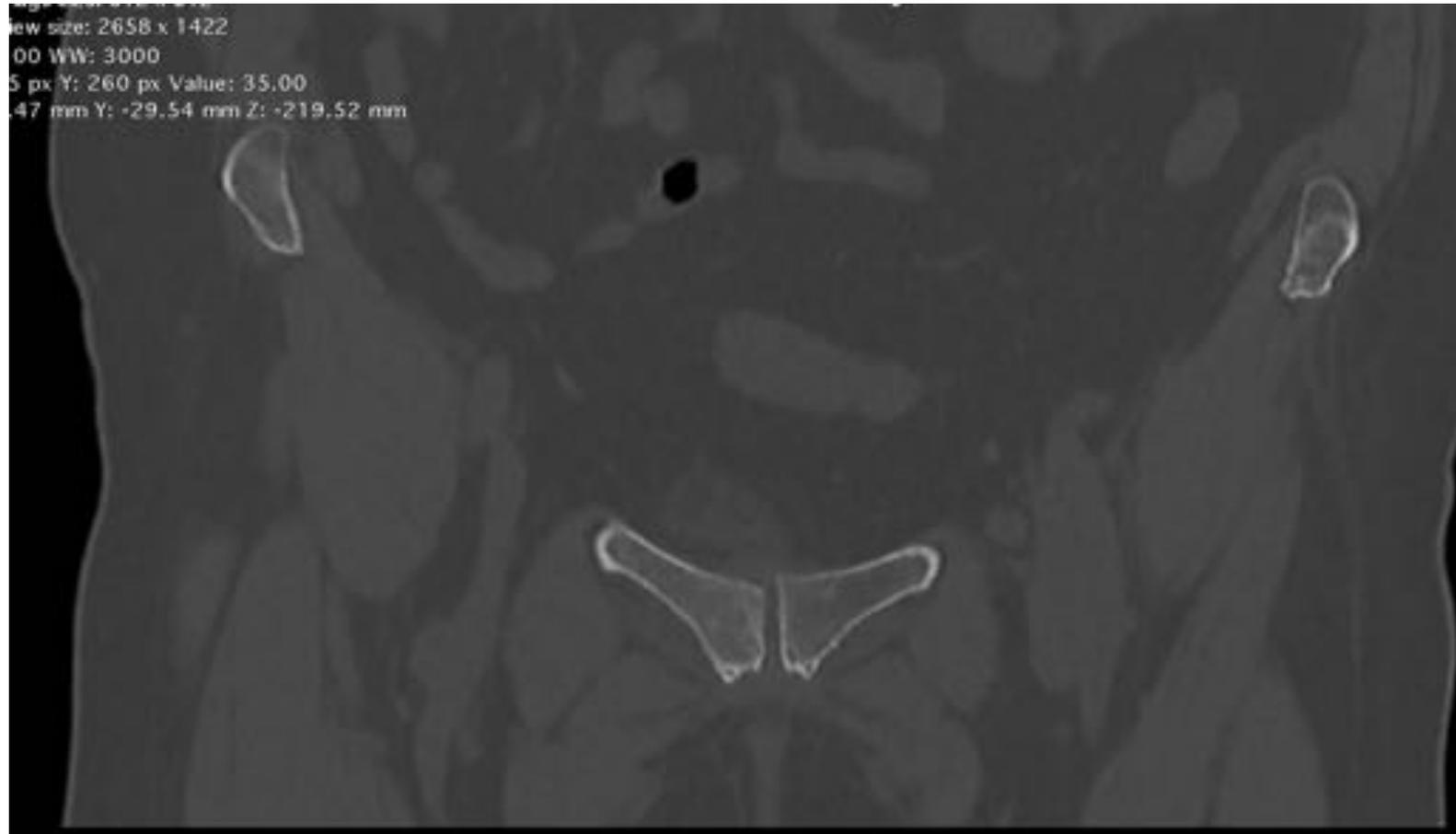

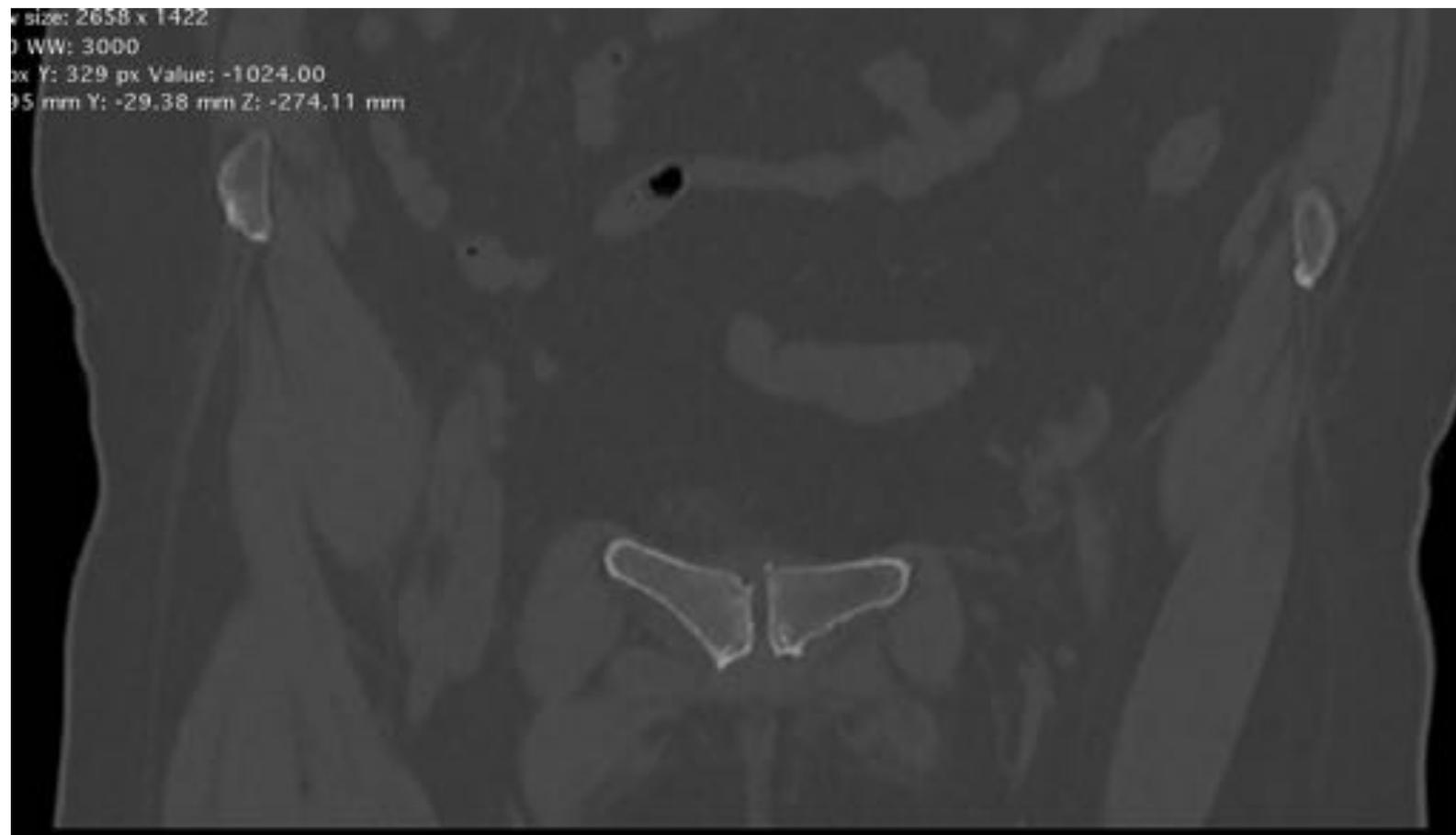

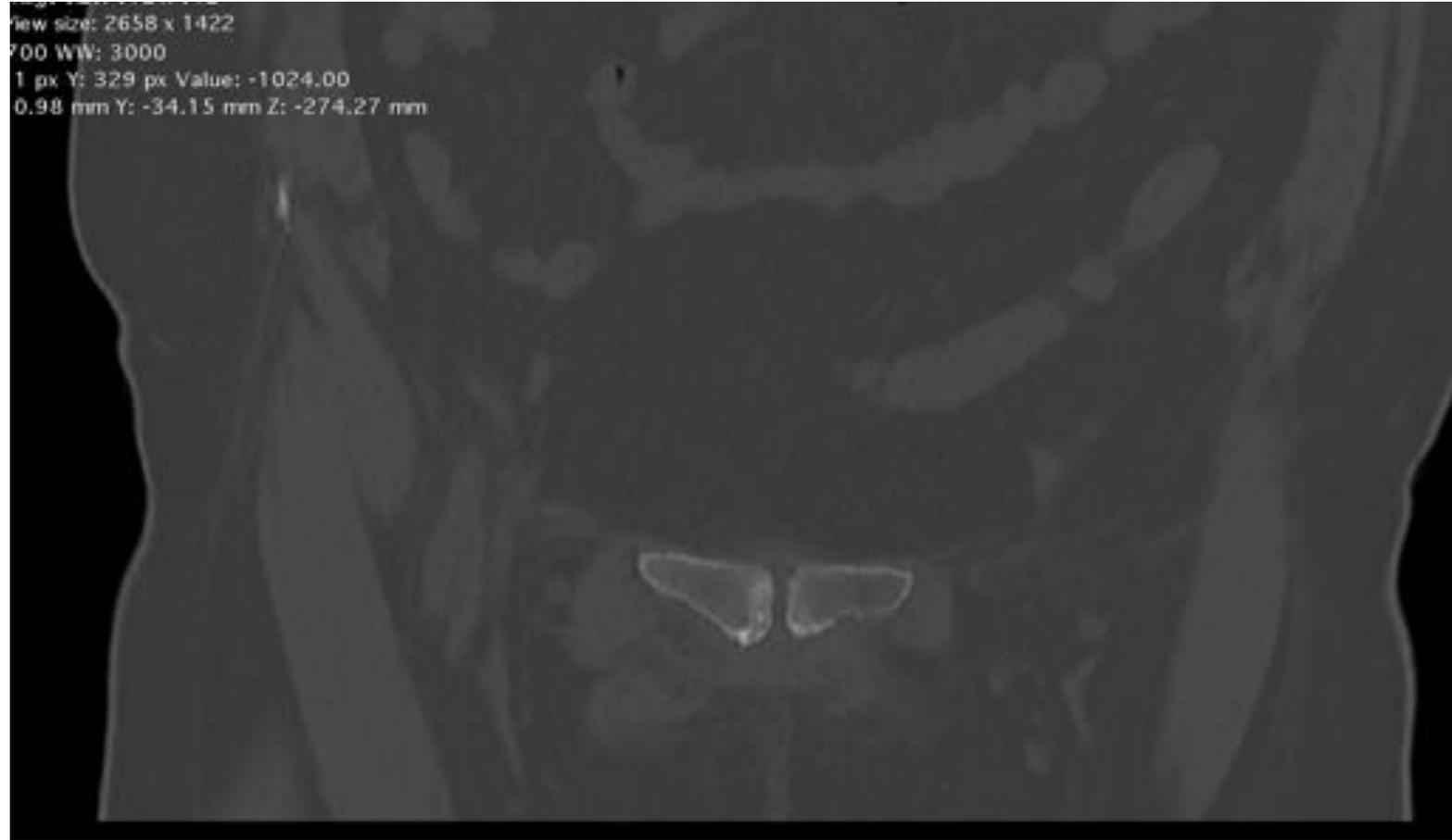

New size: 2658 x 1422
700 WW: 3000
1 px Y: 329 px Value: -1024.00
0.98 mm Y: -34.15 mm Z: -274.27 mm







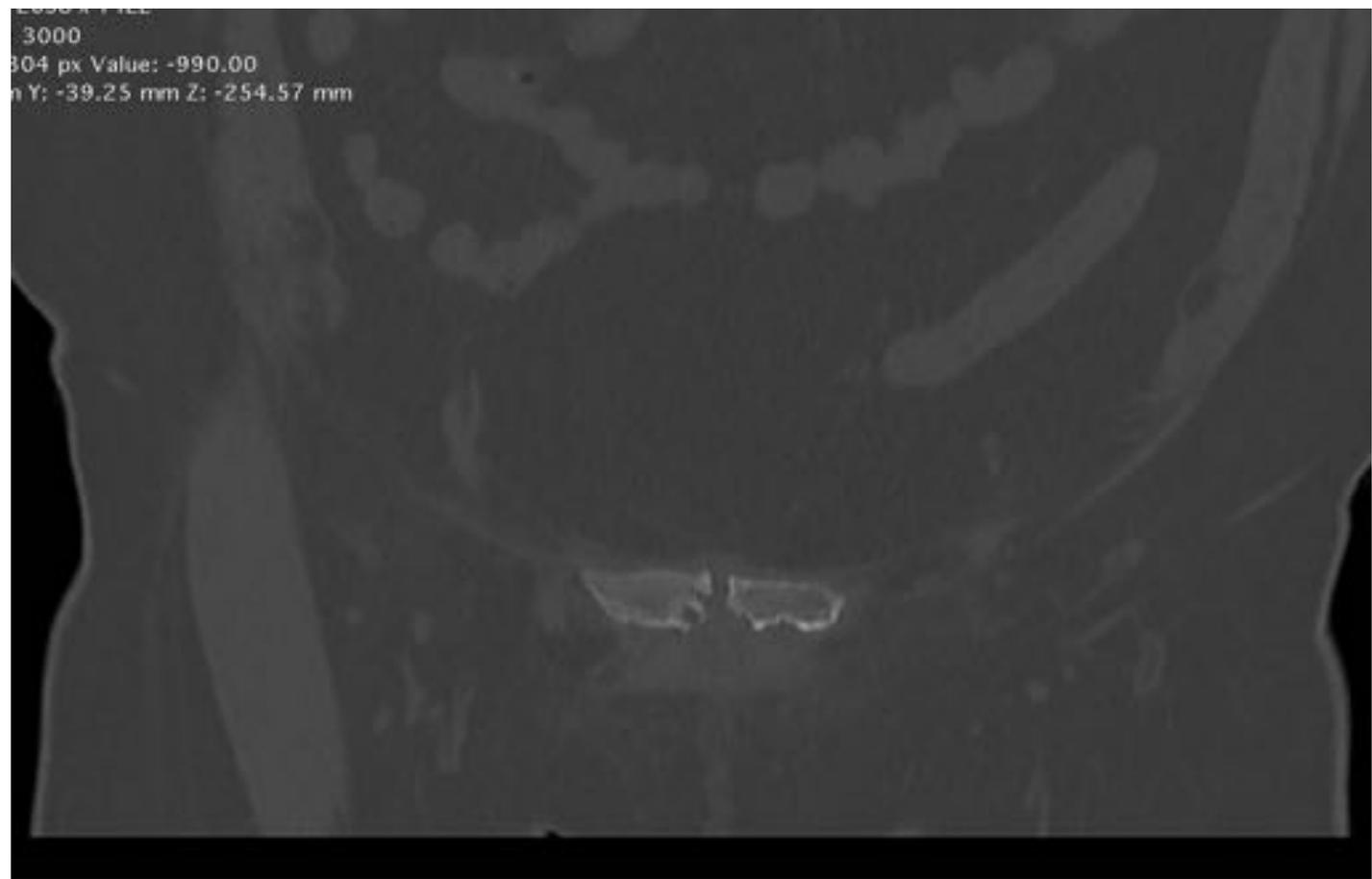

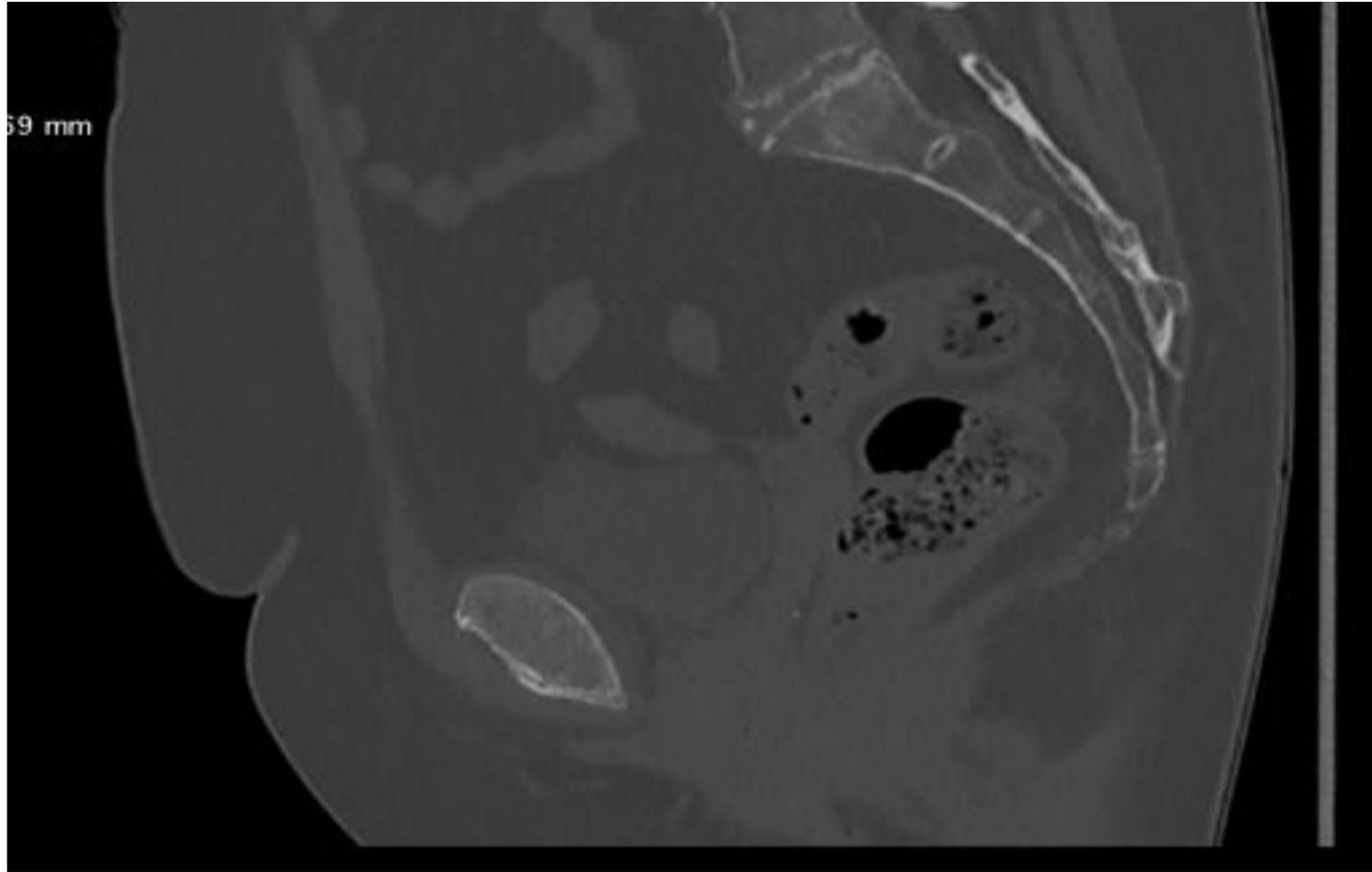

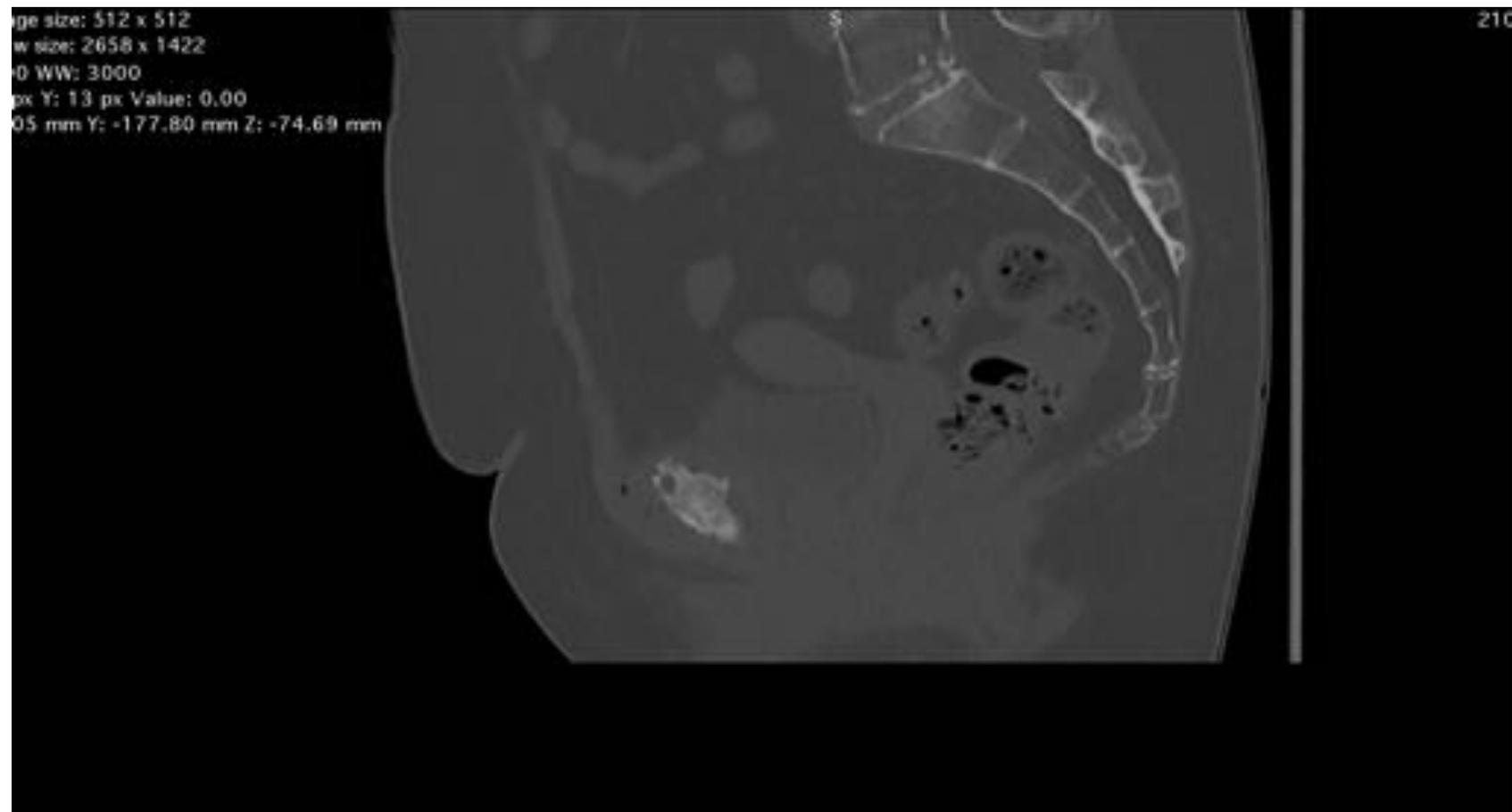

- Arthropathie microcristalline de la symphyse, chondrocalcinose
- Thérapeutique : AINS peu efficace (gastrite) colchicine sans effet
Corticothérapie cortancyl (30 mg/j) efficace mais récidive à l'arrêt

Infiltration de la symphyse par diprostene ?

Anakinra ?